

Journal of Clinical and Basic Research



Online ISSN: 2538-3736

Case report

Thymic Dermoid Cyst: A Rare Anterior Mediastinal Mass

Reza Afghani¹*¹, Roozbeh Cheraghali¹, Mahshid Mehrjerdian², Hanieh Raghimi¹, Sina Mohajernoei¹

1. School of Medicine, Golestan University of Medical Sciences, Gorgan, Iran ORCID ID: 0000-0001-6768-2446

2. Department of Pathology, School of Medicine, Golestan University of Medical Sciences, Gorgan, Iran

*Correspondence: Reza Afghani, Assistant Professor of Surgery, 5th Azar Hospital, Gorgan,

Golestan Province, Iran Tel: +9832220561

Email: af_med75@yahoo.com

Received April 1, 2021

Accepted May 17, 2021

ABSTRACT

Background: Thymic epidermoid cysts are very rare. These masses arise from migration of ectodermal cells into the tissue that does not contain these cells. The imaging findings are non-specific and surgical excision is required to reach definitive diagnosis.

Case description: We describe an asymptomatic woman in her early 40s with an anterior mediastinal mass detected in the spiral chest CT scan for COVID 19. She underwent thymectomy and the histopathological exam revealed a dermoid cyst in thymus gland.

Conclusion: The dermoid cysts etiology is unknown and there are many unproven theories. The clinical sign, symptoms and location of the cyst can be variable. Our case was asymptomatic and the cyst was accidently found in the imaging. The initial diagnosis was a thymoma and at the patient's insistence, cystectomy was performed and pathological findings indicated a thymic dermoid cyst.

Keywords: Dermoid cyst; Histopathology; Mediastinal mass thymus.

DOI: 10.29252/Jcbr.5.2.13



This work is licensed under a Creative Commons Attribution 4.0 License.

© The authors

INTRODUCTION

Dermoid cysts are rare, benign cutaneous tumors (1-3), which are often congenital and present at birth (3-6). These cysts can contain all three embryonic layers, and their anomaly is caused by the migration of the ectodermal layer through the lines of skin's merger (3, 7, 8). Dermoid cysts are most commonly found in the ovaries, the testes, retroperitoneum, sacrococcygeal region and on the head, nose, neck as well as the frontal, orbital and oral cavities (3, 4, 9-11). Thymic dermoid cysts are extremely rare, the location in the thymus gland is atypical and imaging findings are nonspecific. They usually have a good prognosis, but to obtain

tissue diagnosis and exclude other entities, surgical resection is required (12).

CASE PRESENTATION

A woman in her early 40s was admitted to the hospital for elective thymectomy because of presence of a 25×16 mm hypodense and heterogeneous mass in the thymus gland (Figure 1). The patient was asymptomatic and after taking a spiral chest CT scan for Covid-19, an anterior mediastinal mass was accidentally noticed.

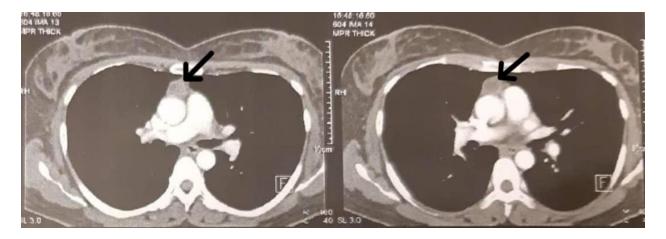

Figure 1. Spiral chest CT scan with IV contrast (Mediastinal view). A 25×16 mm hypodense and heterogeneous mass in the thymus gland (showed by arrow).

She also had a 12 mm pulmonary nodule in the right upper lobe (Figure 2). There was no history of chest trauma and surgery. All tumor markers were evaluated and reported in normal range. Mammography and abdominopelvic cavity CT scan with IV & oral contrast revealed no abnormality. CT guided biopsy of the right pulmonary nodule

was negative for malignancy. Because of the patient's appetence for surgery, thymus gland was resected and submitted for histopathological analysis. Although we expected the mass to be a small thymoma, the pathology result indicated dermoid cyst in the thymus gland.

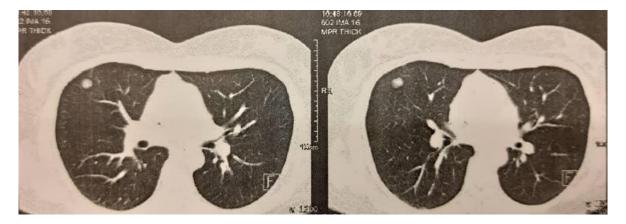

<u>Figure 2</u>. Spiral chest CT scan (Parenchymal view). A 12 mm pulmonary nodule in the right upper lobe.

DISCUSSION

Rare cases of thymic dermoid cysts have been reported, and thymus is an unusual location to form and contain these masses (12). Sequestration and proliferation of epidermal cells originating from ectoderm within the thymic tissue might be the main reason for the formation of these cysts in the thymus (8, 12, 13). It can be a rare differential diagnosis of anterior mediastinal masses such as neoplasm of thymus origin, thymoma, lymphoma and teratoma (12). Because of the small size and slow growing nature, the imaging findings are nonspecific and misleading (2, 12). There is no imaging modality to help toward a definitive diagnosis; therefore, surgical resection may be required (12). A cystic lesion filled with laminated keratin and lined by stratified squamous epithelium with granular layer is the pathological description for a dermoid cyst.

CONCLUSION

The dermoid cyst etiology is unknown and there are many unproven theories. The clinical sign, symptoms and location can be variable. Our patient was asymptomatic and the cyst was accidently found with imaging. The initial diagnosis was a thymoma and at the patient's insistence, cystectomy was performed and pathological findings indicated dermoid cyst.

ACKNOWLEDGEMENTS

None.

DECLARATIONS

Funding

Not applicable.

Ethics approvals and consent to participate

Consent was obtained from the patient after ensuring the confidentially of personal information.

Conflict of interest

The authors declare that there is no conflict of interest regarding publication of this article.

REFERENCES

<u>1</u>. Kim S-H. Pedunculated tragal dermoid cyst misdiagnosed as an accessory tragus. British Journal of Oral and Maxillofacial Surgery. 2017;55(2):195-7.

[View at Publisher] [DOI] [PubMed] [Google Scholar]

2. Julapalli MR, Cohen BA, Hollier LH,

- Metry DW. Congenital, ill defined, yellowish plaque: the nasal dermoid. Pediatric dermatology. 2006;23(6):556-9.

 [View at Publisher] [DOI] [PubMed]
 [Google Scholar]
- <u>3</u>. Shareef S, Ettefagh L. Dermoid Cyst. StatPearls [Internet]. 2020. [View at Publisher] [PubMed] [Google Scholar]
- 4. Orozco Covarrubias L, Lara Carpio R, Saez De Ocariz M, Duran Mckinster C, Palacios Lopez C, Ruiz Maldonado R. Dermoid cysts: a report of 75 pediatric patients. Pediatric dermatology. 2013;30(6):706-11. [View at Publisher] [DOI] [PubMed] [Google Scholar]
- <u>5.</u> Prior A, Anania P, Pacetti M, Secci F, Ravegnani M, Pavanello M, et al. Dermoid and epidermoid cysts of scalp: case series of 234 consecutive patients. World neurosurgery. 2018;120:119-24. [View at Publisher] [DOI] [PubMed] [Google Scholar]
- <u>6</u>. Pollard ZF, Calhoun J. Deep orbital dermoid with draining sinus. American journal of ophthalmology. 1975;79(2):310-3.

 [View at Publisher] [DOI] [PubMed]
 [Google Scholar]
- 7. Khalighinejad F, Hajizadeh M, Mokhtari A, Rakhshan R, Hajizadeh M, Rezvani M. Spinal Intradural Extramedullary Dermoid Cyst. World Neurosurgery. 2020;134:448-51. [View at Publisher] [DOI] [PubMed] [Google Scholar]
- 8. Nakajima K, Korekawa A, Nakano H,

- Sawamura D. Subcutaneous dermoid cysts on the eyebrow and neck. Pediatric Dermatology. 2019;36(6):999-1001. [View at Publisher] [DOI] [PubMed] [Google Scholar]
- <u>9</u>. Iacono C, Zamboni G, Di Marcello R, Zicari M, Maran M, Montresor E, et al. Dermoid cyst of the head of the pancreas area. International journal of pancreatology. 1993;14(3):269-73. [View at Publisher] [DOI] [PubMed] [Google Scholar]
- <u>10</u>. Lane J, Vance A, Finelli D, Williams G, Ravichandran P. Dermoid cyst of the pancreas: a case report with literature review. Journal of radiology case reports. 2012;6(12):17. [View at Publisher] [DOI] [PubMed] [Google Scholar]
- 11. Jeong J, Choi YJ, Lee K, Choi HS. Dermoid Cyst in the Postauricular Area. Journal of Craniofacial Surgery. 2020;31(7):e664-e5. [View at Publisher] [DOI] [PubMed] [Google Scholar]
- 12. Qureshi JM, Pagano B, Mueller J, Schumacher L, Velosa C, Hartman MS. Thymic epidermoid cyst: clinical and imaging manifestations of this rare anterior mediastinal mass. Case reports in radiology. 2016;2016. [View at Publisher] [DOI] [PubMed] [Google Scholar]
- <u>13</u>. Boehm T. Thymus development and function. Current opinion in immunology. 2008;20(2):178-84.

[View at Publisher] [DOI] [PubMed] [Google Scholar]

How to Cite: Afghani R, Cheraghali R, Mehrjerdian M, Raghimi H, Mohajernoei S. Thymic Dermoid Cyst: A Rare Anterior Mediastinal Mass. Journal of Clinical and Basic Research. 2021; 5 (2):13-16